Dosimetric comparison of intra-cavitary brachytherapy technique with free-hand (intra-cavitary + interstitial) technique in cervical cancer

Dr Sumukh Jamadagni, MD¹, Dr Arul Ponni TR, MD, Prof.², Revathy P, MSc²

¹Department of Radiation Oncology, Vijayanagar Institute of Medical Sciences, Bellary, India, ²Department of Radiation Oncology, Ramaiah Medical College and Hospitals, Ramaiah University of Applied Sciences, Bengaluru, India

Abstract

Purpose: The aim of the study was to dosimetrically compare intra-cavitary brachytherapy technique (ICBT) with free-hand (intra-cavitary + interstitial, IC + IS) technique.

Material and methods: Twenty seven locally advanced carcinoma cervix patients were included in the study. Patients with more than medial $1/3^{\rm rd}$ parametrial residual disease without extending upto lateral pelvic wall were included, following external beam radiotherapy (EBRT), in which cobalt-60 high-dose-rate (60 Co HDR) brachytherapy source was used. Dose for both plans were 6.5 Gy × 4 fractions, 2 fractions per day, 6 hours apart, over 2 days. Freehand brachytherapy technique, consisted of placement of central tandem and 2 ovoids along with needles without using template, was applied. Two plans were generated by activating and deactivating the needles, and compared by normalizing to V_{100} .

Results: A total of 79 needles were applied. Using paired-t test, dosimetric comparison of both the plans was done. Free-hand plan had a significant higher mean V_{90} (volume receiving 90% of the dose) of 94.2% compared with 87.22% in ICBT plan ($p \le 0.0001$). Free-hand and ICBT plans presented a mean V_{100} values of 89.06% and 81.51% ($p \le 0.0001$), respectively, favoring free-hand plan. The mean D_{90} (dose to 90% volume), D_{98} , and D_{100} of free-hand plan were 6.28 Gray (Gy), 4.91 Gy, and 3.62 Gy, respectively, but equivalent parameters in ICBT plan were 5.26 Gy, 3.72 Gy, and 2.61 Gy, with p value ≤ 0.0001 . In both the plans, D_{2cc} of the bladder, rectum, and sigmoid were 4.59 Gy, 3.98 Gy, 2.77 Gy, and 4.46 Gy, 3.90 Gy, 2.67 Gy, respectively, with no statistical significance.

Conclusions: Free-hand brachytherapy (IC + IS) achieves a statistically significant better dose distribution to high-risk clinical target volume (HR-CTV) comparing with ICBT technique with similar dose to organs at risk.

J Contemp Brachytherapy 2024; 16, 1: 28–34 DOI: https://doi.org/10.5114/jcb.2024.135629

Key words: carcinoma cervix, intra-cavitary brachytherapy, IC + IS, free-hand technique, dose volume histogram, organs at risk.

Purpose

After breast cancer, colorectal cancer, and lung cancer, cervical cancer is the fourth most common cancer in women in the world. Approximately 604,127 new cases of cervical cancer and 341,831 deaths from this disease occurred in 2020 worldwide [1]. Low- and middle-income countries accounted for 90% of the incidence and mortality [2]. India accounts for nearly one-fifth of the global cervical cancer cases, with 2.01% cumulative risk of incidence and 1.3% cumulative risk of death from this disease [3].

Current standard of treatment for locally advanced carcinoma cervix is external beam radiotherapy (EBRT) with concurrent chemotherapy followed by brachytherapy (BT) [4], the latter contributing to excellent local con-

trol to a total EQD₂ of 85-90 Gy equally divided between EBRT and brachytherapy [5].

Intra-cavitary brachytherapy (ICBT) and interstitial brachytherapy (ISBT) are two most common types of BT following EBRT. A comparatively lesser implemented third type of brachytherapy, free-hand technique (intra-cavitary + interstitial, IC + IS) is a combination of intra-cavitary brachytherapy and placement of needles, without the use of a template in a selected group of patients. In view of an increased patient load to up to 6-8 cervix brachytherapy patients per week, and more than 2/3rd of patients with locally advanced stages, with limited number of ISBT templates, we implemented IC + IS technique in selected sub-set of patients in order to reduce waiting period.

Address for correspondence: Dr Arul Ponni TR, MD, Prof., Department of Radiation Oncology, Ramaiah Medical College and Hospitals, Ramaiah University of Applied Sciences, 560054 Bengaluru, India, phone: +91-9845438220,

■ e-mail: arulponni@gmail.com

Accepted: 19.01.2024 Published: 23.02.2024

Received: 19.10.2023

There are few studies describing this technique in the literature. Therefore, in the current study, we dosimetrically compared ICBT with free-hand technique (IC + IS).

Material and methods

After obtaining ethical clearance and informed consent from patients, this prospective dosimetric study was conducted among 27 histologically proven locally advanced carcinoma cervix patients. All of them received EBRT to a dose of 45 Gy in 25 fractions, over 5 weeks using three dimensional conformal radiotherapy (3D-CRT), along with 4-6 cycles of concurrent weekly cisplatin/carboplatin chemotherapy [6].

Brachytherapy was applied under combined spinal epidural anesthesia within 10 days following completion of EBRT. Apart from the central disease, patients with more than medial $1/3^{rd}$ parametrial residual disease but not extending up to lateral pelvic wall at brachytherapy were considered for free-hand technique. Based on findings from examination under anesthesia (EUA), the number of needles to be placed was decided. IC + IS technique was done following catheterization of the bladder.

Free-hand (IC + IS) technique

Figure 1 shows free-hand brachytherapy technique with the position of needles and intra-cavitary applicators. A sterile plastic suction catheter was cut appropriately to obtain two small pieces of ~4 cm in length each, to accommodate 2-3 needles, 1 cm apart.

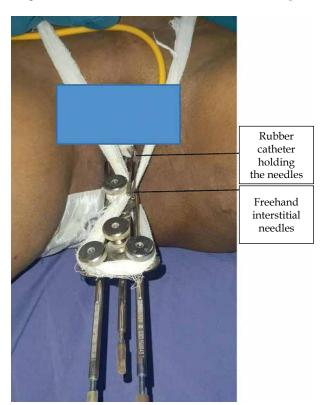

Fig. 1. Intra-cavitary brachytherapy (ICBT) applicators with free-hand needles $in\ situ$

Using a sterile marker pen, 3 points were marked on these suction tubes 1 centimeter apart. Based on the decision, needles were inserted at the marked points on the suction catheter. One piece of this catheter was fixed at 4 cm behind the tip of needles, and the other piece at the distal end of needles to stabilize the applicators. Based on pre-EBRT MRI and EUA (evaluation under anesthesia) findings, the length of needles inserted during brachytherapy was decided. Since all our patients had combined spinal-epidural anesthesia, during CT simulation, the position of needles was verified and corrected if required. The distance between the needles was kept at minimum of 1 cm and less than 2 cm. If anatomy was favorable, 3 needles were inserted, whereas in narrow or conical vagina, 2 needles were inserted. Figure 2 demonstrates the alignment and position of needles with respect to ICBT applicator. Tandem of appropriate length was inserted into the uterine cavity. Following insertion of the central tandem, the needles were inserted at the respective side of the fornix and two ovoids on either side of the tandem medially to the needles. After securing the applicators in place, careful vaginal packing was done using betadine-soaked gauze to displace the bladder and rectum, and also to augment the applicator's stability. Rectal tube was placed for instilling diluted contrast in the rectum during simulation. Computerized tomography (CT) simulation was performed with 2.5 mm slice thickness. For the bladder and rectum delineation, contrast mixed with normal saline (NS) was instilled. CT images were transferred to HDR Plus treatment planning system (TPS), version 3.0.8.

Brachytherapy planning

High-risk clinical target volume (CTV $_{\rm HR}$) was delineated based on EUA findings at brachytherapy and pre-EBRT MRI that defined CTV $_{\rm IR}$, or a 1 cm margin around HR-CTV $_{\rm CT}$ according to Viswanathan et~al. guidelines [7]. Therefore, one centimeter margin to CTV $_{\rm HR}$ formed intermediate-risk clinical target volume (CTV $_{\rm IR}$). According to our department protocol, the bladder, rectum, and sigmoid were contoured, and constraints were assigned.

Multiplanar reconstruction view was utilized for applicator digitization. Surface control points were created on CTV $_{\rm HR}$ and OARs. Forward treatment plan was generated in HDR Plus v. 3.0.8 TPS using Task Group 43 (TG-43) algorithm [8, 9]. Dose constraints were 6.5 Gy to CTV $_{\rm HR}$, 5 Gy to 2 cc bladder, and 4 Gy to 2 cc rectum and sigmoid colon. Re-shaper tool was applied for optimiza-

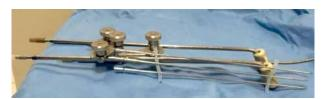

Fig. 2. Position of free-hand needles with respect to Fletcher suit applicator in intra-cavitary + interstitial (IC + IS) technique

Table 1. Patient characteristics and frequency

Characteristics	Total number of patients, $N = 27 (100\%)$ $n (\%)$
Age (years)	
≤ 50	11 (40.7)
> 50	16 (59.3)
Comorbidities	
Nil	11 (40.7)
Hypertension	5 (18.5)
Diabetes	5 (18.5)
Both	6 (22.2)
Stage	
IIB	8 (30)
IIIB	19 (70)
Histopathology	
Squamous cell carcinoma	27 (100)
Chemotherapy	
Cisplatin	25 (93)
Carboplatin	2 (7)
Number of needles	
Unilateral 3 needles	17 (63)
Unilateral 2 needles	8 (30)
Bilateral 3 needles	2 (7)

tion to achieve better $\ensuremath{\mathsf{CTV}_{\mathsf{HR}}}$ coverage and minimize dose to OARs.

Needle dwell positions were activated inside the $\ensuremath{\mathsf{CTV}_{\mathsf{HR}}}$ volume. Two unique plans were created for each patient. The ICBT plan was devised by deactivating freehand needles and planning with the central tandem and two ovoids only, whereas the free-hand plan was generated by including free-hand needles with the central tandem and ovoids. The target volume coverage of highrisk clinical target volume (HR-CTV) and OARs (organs at risk) dose of the bladder, rectum, and sigmoid were compared between these two plans. A dose of 6.5 Gy per fraction to a total of four fractions was prescribed to HR-CTV. Dosimetric comparison between these two plans was done by analyzing dose volume histograms (DVH) and documenting dose to HR-CTV using V₉₀ (%), V_{100} (%), V_{150} (%), V_{200} (%), D_{90} (Gy), D_{98} (Gy), D_{100} (Gy), and D_{2cc} for OARs.

All fractions were delivered over two days, with minimum of six hours gap between two fractions, in a single session [10]. All patients were treated using BEBIG Multisource cobalt-60 (60 Co) HDR afterloader (model A.1.86). EQD₂ for 2 cm³ of the bladder, rectum, sigmoid, D₉₀, and D₉₈ were calculated for both the plans using the following formula:

BED = nd $(1 + d/\alpha/\beta)$ and EQD₂ = BED/[1 + $(2/\alpha/\beta)$],

where n is the number of fractions and d is the dose per fraction. The α/β ratio was considered as 3 for the normal tissue and 10 for the tumor.

Statistical analysis

Sample size was calculated based on a previous study conducted by Oike $et\ al.$ [11], where considering D_{90%} coverage in IC/IS plan, it was found to be $118\pm22\%$. In the present study, considering the power of 80%, relative precision of 7%, and confidence level of 95%, minimum sample size was calculated to be 27. Statistical software, SPSS Inc., version 18.0 was used for data analysis, with p-value of < 0.05 considered statistically significant. Qualitative variables were presented as frequency and percentage. All quantitative variables were analyzed using mean and standard deviation parameters. With paired t- test, different doses were compared and statistical significance was determined.

Results

Patient characteristics are summarized in Table 1. Our study included a total of 27 patients, with a mean age of 55 years, ranging between 43 and 74 years. All the patients received EBRT to a dose of 45 Gy in 25 fractions using 3D-CRT technique. All brachytherapy plans were optimized to 6.5 Gy per fraction to a total of 4 fractions in this dosimetric study. The number of needles inserted was influenced by the extent of residual parametrial disease and vaginal anatomy. A total of 79 needles were used in the study, ranging from a minimum of 2 needles to maximum of 6 needles for a patient.

DVH parameters

The HR-CTV of V_{90} and V_{100} showed statistical significance with p-value of < 0.0001, favoring the free-hand technique; however, it did not show significant difference for V_{150} and V_{200} . Upon comparison of D_{90} , D_{98} , and D_{100} , the mean values in the ICBT plan were 5.26 Gy, 3.72 Gy, and 2.61 Gy, while in the free-hand plan, the mean values were 6.28 Gy, 4.91 Gy, and 3.62 Gy, respectively, with statistically significant p-value of < 0.0001 (Table 2). The calculation of EQD $_2$ values led to the following results. In the free-hand plan, EQD $_2$ values of D_{90} , D_{98} , and D_{100} were 78.47 Gy, 68.85 Gy, and 60.81 Gy, respectively. However, the corresponding parameters in the ICBT plan were 71.07 Gy, 61.50 Gy, and 55.35 Gy, respectively, with all free-hand values being statistically significant ($p \le 0.0001$).

OARs dose

Table 3 demonstrates comparison of OARs doses with ICBT and free-hand techniques, with no statistical difference between these two methods. The mean EQD₂ for the bladder D_{2cc} was 70.08 Gy and 71.28 Gy for the ICBT and free-hand plans, respectively, with no statistical significance (p = 0.92).

The EQD₂ for the rectum was 64.94 Gy in the ICBT technique vs. 65.57 Gy in the free-hand technique, and was statistically non-significant (p = 0.18). Similarly,

HR-CTV parameters Free-hand p-value (< 0.05 significant) Mean ±SD < 0.0001 94.2 ±2.52 V₉₀ (%) 87.22 ±2.91 V₁₀₀ (%) 81.51 ±2.90 89.06 ±3.47 < 0.0001 V₁₅₀ (%) 50.59 ±6.24 53.15 ±6.85 0.06 V₂₀₀ (%) 28.03 ±4.46 27.63 ±4.19 0.62 D₉₀ (Gy) 5.26 ±0.86 (81%) 6.28 ±0.57 (97%) < 0.0001 < 0.0001 D₉₈ (Gy) 3.72 ±0.76 (57%) 4.91 ±0.73 (75%) D₁₀₀ (Gy) 2.61 ±0.59 3.62 + 0.61 < 0.0001

Table 2. Comparison of mean dose of high-risk clinical target volume (HR-CTV) between intra-cavitary brachytherapy (ICBT) and free-hand plans

 EQD_2 for the sigmoid was 55.95 Gy in the ICBT plan and 56.59 Gy in the free-hand plan, with a p-value of 0.16.

Discussion

It has been well-established that there is a significant correlation between dose to target volume and local control in carcinoma cervix [12]. The need for ISBT arises when there is more than medial 1/3rd parametrium involvement. However, ISBT is invasive, tedious, resource- intensive, time-consuming procedure, causing discomfort for the patient. In order to overcome these, a combination of intra-cavitary and interstitial brachytherapy was implemented. The current prospective dosimetric study compared intra-cavitary and free-hand brachytherapy techniques in patients with locally advanced carcinoma cervix. Similar dosimetric studies comparing ICBT with combined IC + IS brachytherapy technique by generating 2 separate plans for each patient have been conducted, including Akbarov et al. [13], Qu et al. [14], Tambaş [15], and Nomden et al. [16], using IC/IS applicators. However, among the combined IC/IS approaches, only a few authors, such as Yoshio et al. [17], Liu et al. [18], Wang et al. [19], and Bajwa et al. [20] have correlated DVH parameters between ICBT and free-hand IC + IS techniques.

Assessment of parametria

In the present study, the decision about the number of needles and their positions was done according to EUA findings during brachytherapy, whereas Bajwa *et al.*[20]

Table 3. Mean dose of organs at risk in intracavitary brachytherapy (ICBT) and free-hand technique

D _{2cc}	Mean dose (C	p -value	
	ICBT	Free-hand	
Bladder	4.46 ±0.64	4.59 ±0.57	0.08
Rectum	3.90 ±0.53	3.98 ±0.51	0.15
Sigmoid colon	2.67 ±0.92	2.77 ±0.96	0.22

and Liu *et al.* [18] used pre-brachytherapy MR images. This is probably due to the limited availability of MRI facility in Indian setting. Moreover, a thorough pelvic examination under anesthesia is sufficient to decide about the applicators and needle placement [21].

Free-hand technique

Number of needles

A total of 79 needles were used in our study. It ranged from a minimum of 2 needles to maximum of 6 needles per patient. The number of needles were decided based on the parametrial disease – whether unilateral or bilateral, similar to Yoshio $et\ al.$ study [17]. However, the numbers of needles used for each patient in Wang $et\ al.$ [19] and Liu $et\ al.$ [18] studies were ranging from 4 to 7 and 6.9 \pm 1.4, respectively, which were slightly higher compared with those in our study. This is attributable to the use of image guidance during the procedures.

Table 4. Comparison of D₉₀ (Gy) EQD₂ values among various studies

Study [Ref.]	.] Image used for the procedure guidance and planning	D ₉₀ (Gy) of free-hand plan		Mean D ₉₀ (Gy) of ICBT
		Median	Mean	(p-value)
Wang <i>et al.</i> [19]	CT image plus rectal contrast	94 (83.0-104.0)	-	-
Murakami et al. [27]	Pre-brachy MRI, CT for planning	70.3 (56.2-97.3)	-	-
Liu <i>et al.</i> [18]	CT	-	88.1 ±3.3	76.9 ±5.7 (0.000)
Bajwa et al. [20]	C-arm	=	82.0	-
Yoshio et al. [17]	TRUS and fluoroscopy	-	67.7 ±0.61	57.3 ±1.2 (< 0.0001)
Our study	Pre-EBRT MRI CT for planning	_	78.47	71.07 (< 0.0001)

Free-hand needle approach

The free-hand needle insertion can be performed either trans-vaginally, entering through the fornices into the involved parametrium, or through transperineal approach without a template. However, in Liu *et al.* [18] study, the needles were inserted at 2, 4, 8, and 10 o'clock positions, without using ovoids, while Bajwa *et al.* [20] reported using transperineal approach. In our study, we inserted the needles through the vaginal fornices based on the involved side before the insertion of vaginal ovoids.

Image guidance

Most of the studies used image guidance in the form of ultrasound, CT scan, and C-arm CT for the free-hand interstitial needle insertion (Table 4). CT image guidance was applied by Liu *et al.* [18], whereas Wang *et al.* [19]

along with CT image guidance, used rectal contrast to delineate better while inserting the needles. Trans-rectal ultrasound and fluoroscopy were applied in Yoshio *et al*. [17] study. However, Bajwa *et al*. [20] started their study with the use of C-arm guidance, which did not result in desired implant geometry in the first two cases, as it was a learning curve for them. But subsequently, with C-arm itself, implant geometry was achieved. Image guidance facilitated the usage of a greater number of needles inserted into the involved parametrium with desired implant geometry, achieving adequate depth and minimizing the implant complications.

In our study, the free-hand needle insertion took place without any image guidance due to the lack of resources. The position of needles were sufficient and satisfactory, and there were no needle-related complications, such as bowel injury, confirmed by brachytherapy CT simulation scans (Figure 3).

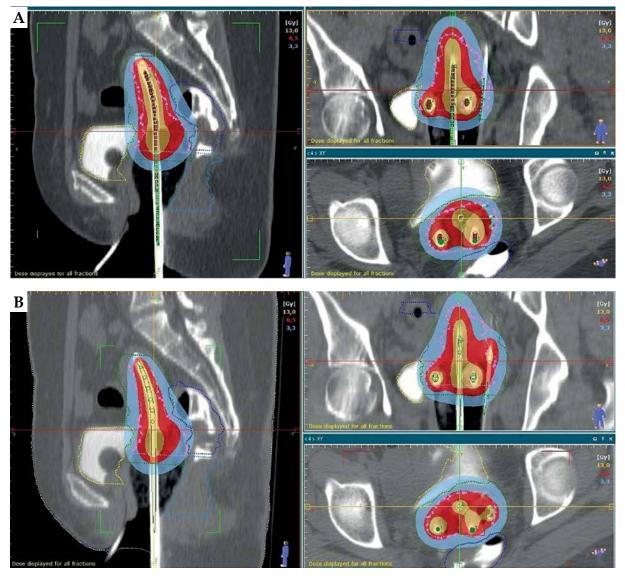

Fig. 3. Isodose distribution in sagittal, coronal, and axial views in intra-cavitary brachytherapy (ICBT) (\mathbf{A}) and intra-cavitary + interstitial (IC + IS) technique (\mathbf{B})

Depth of insertion

The depth of insertion of the needles in our study was uniformly kept at 4 cm from the vaginal fornix, as we did not use image guidance for the needle insertion. There was no procedure-related complications, such as bladder or bowel perforations, due to uniform depth of insertion. However, in a study by Qu *et al.* [14], the mean depth of insertion of the distal parametrial needle was 6.52 ±2.8 cm, as it was done under ultrasound guidance. Moreover, Liu *et al.* [18] demonstrated that 5 of 52 patients (9.6%) suffered intestinal injury; therefore, these needles were not loaded.

Fixation of free-hand needles

In our study, the free-hand needles were fixed using suction catheters, which did not require suturing (Figures 1 and 2). The applicators were stabilized with the help of the gauze tied to the abdomen. In a study by Wang *et al*. [19], the needles were fixed using a button stopper that was sutured to the perineum. Bajwa *et al*. [20] employed sterile pieces of thermoplastic cast and standard interstitial needle screws to stabilize the needles through the holes in aquaplast, which were sutured to the perineum.

DVH parameters

The free-hand and ICBT plans had a mean V_{100} values of 89.06% and 81.51% ($p \le 0.0001$), respectively. Interestingly, no other known free-hand study had compared $V_{90\%}$ values. The V_{100} (%) values in Yoshio *et al.* [17] study were slightly higher than that of the current study (96 ±3.7%). This may be due to the transperineal approach of the needle insertion to cover the entire residual parametrial disease.

However, $V_{150\%}$ and $V_{200\%}$ values of both the plans were not significant in our study, with p-values of 0.06 and 0.62, respectively, which is in line with Yoshio $et\ al.\ [17]$ research. The EQD $_2$ values of D $_{90}$, D $_{98}$, and D $_{100}$ showed statistical significance in the ICBT plan with 71.07 Gy, 61.50 Gy, and 55.35 Gy, respectively, while that of the free-hand plan were 78.47 Gy, 68.85 Gy, and 60.81 Gy, respectively ($p \le 0.0001$).

Liu *et al.* [18] achieved a mean D_{90} of 88.1 ±3.3 Gy as a result of placement of oblique needles, i.e., free-hand needle inserted from the left side of the introitus to the right parametrium and vice versa under image guidance. In a study by Bajwa *et al.* [20], the mean D_{90} was 82 Gy, slightly higher than in our study (Table 4). This may be due to the fact that Bajwa *et al.* inserted transperineal needles under image guidance, which helped to achieve a bit higher D_{90} value than that achieved in the present study.

As a department protocol, we tried to accomplish a maximum EQD₂ of 80 Gy to HR-CTV keeping OARs doses well within 75 Gy EQD₂ for the bladder and 65 Gy EQD₂ for the rectum. This is based on Viswanathan *et al.* [22] study reporting that with CT-based planning, there is an over-estimation of the width of HR-CTV as compared with MRI-based planning [23, 24]. This leads to an increased volume receiving prescription dose. Hence, the D90 value in our study is relatively smaller compared

with other studies. This is supported by our department data, [23, 25], showing a local control rate of 87.14% at 2 years in locally advanced carcinoma cervix patients.

In our study, in the free-hand and ICBT plans, the D_{2cc} values of the bladder, rectum, and sigmoid were 4.59 Gy, 3.98 Gy, and 2.77 Gy, and 4.46 Gy, 3.90 Gy, and 2.67 Gy, respectively, with no statistical significance (p = 0.08, 0.15, 0.2, respectively) as the needles were placed in the parametrium laterally. In terms of EQD₂, the D_{2cc} values of the bladder, rectum, and sigmoid were 70.08 Gy, 64.94 Gy, and 55.95 Gy in the ICBT plan, respectively. Similarly, the D_{2cc} EQD₂ values of the bladder, rectum, and sigmoid were 71.28 Gy, 65.57 Gy, and 56.59 Gy in the free-hand plan, respectively.

Advantages of free-hand technique

Patient's comfort was one of the major advantages of the free-hand brachytherapy; this procedure was well-tolerated compared with interstitial brachytherapy. This is probably due to the fact that the free-hand technique involves insertion of needles through vaginal fornices, whereas in interstitial brachytherapy, needles are inserted transperineally using a template, causing significant discomfort in ISBT patients. Therefore, regarding patient's comfort, the free-hand technique is better than interstitial brachytherapy in suitably selected patients. Patients tolerated this procedure well with combined spinal-epidural anesthesia, with top-up at regular intervals.

Applicator removal

Free-hand needles were removed following the removal of ovoids and central tandem, so that we could assess and appropriately manage any possible bleeding occurring due to the removal of needles. As compared with template-based interstitial brachytherapy associated with a significant amount of bleeding on removal of the applicators, especially from the needle entry points over the perineal skin, minimal or no bleeding were noticed on removal of needles in the free-hand brachytherapy technique, as the needles were inserted through the fornices and not through the perineum. In our study, in a very few patients, the bleeding points were easily managed with application of appropriate pressure using a gauze pad.

Another notable advantage is that the free-hand brachytherapy technique can be used in clinical setting where multiple applications are practiced, as in Yoshio et al. [17] and Liu et al. [18]studies, instead of treating all fractions in a single-application setting. Added advantages in an outpatient setting include lower risk of hospital-acquired infection, lower financial cost to patient, and better workflow protocol within the department [26].

In this study, we observed that there was a better CT- V_{HR} coverage and OARs doses equivalent to that of intra-cavitary brachytherapy technique, showing a trend towards usage of the free-hand technique in suitable locally advanced carcinoma cervix patients [27].

Lack of image guidance during application is the only limitation of our study. MR imagining was not considered as part of our study.

Conclusions

The free-hand technique (IC + IS) is a relatively simple procedure, and provides a greater degree of freedom for needle insertion resulting in greater patient's comfort when compared with ISBT and other template-based techniques. The target volume coverage was statistically significant when compared with ICBT, with no difference in OARs doses. It emerges as a reliable and feasible option for patients with more than medial 1/3rd parametrial residual disease following EBRT, but not extending up to lateral pelvic wall. However, a clinical comparison of the same is needed in a future study. Therefore, the free-hand technique (IC + IS) is a reliable and practical alternative that can be employed even in resource-limited settings.

Disclosure

The authors report no conflict of interest.

References

- 1. GLOBOCAN 2020: Cancer Today. Available from: https://gco.iarc.fr/today/online-analysis-multi-bars?v=2020 (cited 24 January 2022).
- Sung H, Ferlay J, Siegel RL et al. Global Cancer Statistics 2020: GLOBOCAN estimates of incidence and mortality worldwide for 36 cancers in 185 countries. CA Cancer J Clin 2021; 71: 209-249.
- GLOBOCAN 2020: India Factsheet. Gco.iarc.fr. 2022. Available from: https://gco.iarc.fr/today/data/factsheets/populations/356-india-fact sheets.pdf (cited 24 January 2022).
- NCI/NCCN National Comprehensive Cancer Network: Cervical cancer (version1.2022). https://www.nccn.org/professionals/physician_gls/pdf/cervical.pdf
- Sturdza A, Potter R, Fokdal LU et al. Image guided brachytherapy in locally advanced cervical cancer: Improved pelvic control and survival in RetroEMBRACE, a multicenter cohort study. *Radiat Oncol* 2016; 120: 428-433.
- Chemo radiotherapy for cervical cancer Meta-analysis Collaboration (CCCMAC). Reducing uncertainties about the effects of chemoradiotherapy for cervical cancer: individual patient data meta-analysis. Cochrane database Syst Rev 2010; 1: CD008285.
- Viswanathan AN, Erickson B, Gaffney DK et al. Comparison and consensus guidelines for delineation of clinical target volume for CT- and MR-based brachytherapy in locally advanced cervical cancer. *Int J Radiat Oncol Biol Phys* 2014; 90: 320-328
- Safigholi H, Chamberland MJP, Taylor REP et al. Update of the CLRP Monte Carlo TG-43 parameter database for high-energy brachytherapy sources. Med Phys 2023; 50: 1928-1941.
- The CLRP TG-43 Parameter Database for Brachytherapy, H. Safigholi, M.J.P. Chamberland et al.; version 2 Carleton University Canada's Capital University CLRP TG-43 Database, V2.
- Ravindran E, Kumar M, Gururajachar JM et al. Interinstitutional comparison of treatment practice for cervical cancer with special emphasis on brachytherapy. J Contemp Brachytherapy 2019; 11: 423-427.
- 11. Oike T, Ohno T, Noda S et al. Can combined intracavitary/interstitial approach be an alternative to interstitial brachytherapy with the Martinez Universal Perineal Interstitial Template (MUPIT) in computed tomography-guided adaptive brachytherapy for bulky and/or irregularly shaped gynecological tumors? *Radiat Oncol* 2014; 9: 222.

- Pötter R, Dimopoulos J, Georg P et al. Clinical impact of MRI assisted dose volume adaptation and dose escalation in brachytherapy of locally advanced cervix cancer. *Radiother Oncol* 2007; 83: 148-155.
- 13. Akbarov K, Guliyev E, Aliyeva N et al. Intracavitary versus intracavitary/interstitial HDR brachytherapy for cervical cancer: Dose difference to high risk clinical target volume. *Brachytherapy* 2017; 16: S61-S62.
- Qu HD, Han DM, Zhang N et al. Intracavitary/interstitial applicator plus distal parametrial free needle interstitial brachytherapy in locally advanced cervical cancer: A dosimetric study. Front Oncol 2021; 10: 621347
- 15. Tambaş M. Therapeutic benefit of intracavitary-interstitial brachytherapy in cervical cancer patients with small and large high-risk clinical target volume. *TJ Oncol* 2021; 36: 4.
- Nomden CN, de Leeuw AA, Moerland MA et al. Clinical use of the utrecht applicator for combined intracavitary/interstitial brachytherapy treatment in locally advanced cervical cancer. Int J Radiat Oncol Biol Phys 2012; 82: 1424-1430.
- 17. Yoshio K, Murakami N, Morota M et al. Inverse planning for combination of intracavitary and interstitial brachytherapy for locally advanced cervical cancer. *J Radiat Res* 2013; 54: 1146-1152.
- 18. Liu Z, Guo J, Zhao Y et al. Computed tomography-guided interstitial brachytherapy for locally advanced cervical cancer: Introduction of the technique and a comparison of dosimetry with conventional intracavitary brachytherapy. *Int J Gynecol Cancer* 2017; 27: 768-775.
- 19. Wang Y, Ye W, Du L et al. Dose-volume parameters and clinical outcome of CT-guided free-hand high-dose-rate interstitial brachytherapy for cervical cancer. *Chin J Cancer* 2012; 31: 598-604.
- Bajwa HK, Singareddy R, Krishnam Raju A. Outcomes of freehand interstitial brachytherapy in advanced gynecologic malignancies. *Brachytherapy* 2020; 19: 669-673.
- Mahantshetty U, Gudi S, Singh R et al. Indian Brachytherapy Society Guidelines for radiotherapeutic management of cervical cancer with special emphasis on high-dose-rate brachytherapy. J Contemp Brachytherapy 2019; 11: 293-306.
- 22. Viswanathan AN, Dimopoulos J, Kirisits C et al. Computed tomography versus magnetic resonance imaging-based contouring in cervical cancer brachytherapy: Results of a prospective trial and preliminary guidelines for standardized contours. Int J Radiat Oncol Biol Phys 2007; 68: 491-498.
- International Commission on Radiation Units and Measurements Report. Prescribing, recording, and reporting brachytherapy for cancer of the cervix (ICRU Report 89), Bedhesda 2013.
- 24. Potter R, Tanderup K, Kirisits C et al. The EMBRACE II study: The outcome and prospect of two decades of evolution within GEC-ESTRO GYN working group and the EMBRACE studies. *Clin Transl Radiat Oncol* 2018; 9: 48-60.
- Kumar M, Thangaraj R, Alva RC et al. Interstitial high-doserate brachytherapy using cobalt-60 source for cervical cancer: dosimetric and clinical outcomes from a single institute. *J Contemp Brachytherapy* 2020; 12: 351-355.
- 26. Tan PW, Koh VY, Tang JI. Educational article Outpatient combined intracavitary and interstitial cervical brachytherapy: barriers and solutions to implementation of a successful programme A single institutional experience. *J Contemp Brachytherapy* 2015; 3: 259-263.
- 27. Murakami N, Kobayashi K, Shima S et al. A hybrid technique of intracavitary and interstitial brachytherapy for locally advanced cervical cancer: initial outcomes of a single-institute experience. *BMC Cancer* 2019; 19: 221.